

## Podocyte Injury in Segmental Garland-pattern Poststreptococcal Glomerulonephritis

IJKD 2013;7:356 www.ijkd.org

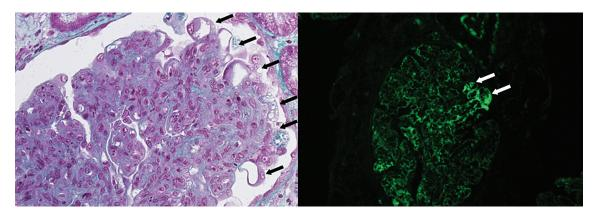

A 13-year-old boy presented with anasarca and hypertension after pharyngitis. Laboratory tests showed serum creatinine, 1.6 mg/dL; albumin, 2.9 g/dL; low C3; elevated antistreptolysin O; urine protein 7.25 g/24 h. A kidney biopsy revealed proliferative glomerulonephritis with humps. A segmental podocytes cap with marked hypertrophy was also identified in some glomeruli (Left). By immunofluorescence, immunoglobulin G and C3 were diffusely scattered in a granular pattern, predominantly along glomerular basement membrane, but sometimes confluent subepithelial deposits showed intense peripheral staining in glomerular segments that resembles a garland (Right). A diagnosis of garland-pattern acute poststreptococcal glomerulonephritis was made. Six months after treatment, serum creatinine level was 0.8 mg/dL and proteinuria was  $2.4 \, \text{g}/24 \, \text{h}$ .

Acute poststreptococcal glomerulonephritis appears to be induced by specific nephritogenic strains of group A beta-hemolytic streptococcus. Subepithelial immune complex deposition causes local inflammation and proteinuria by podocyte disruption and may induce podocyte proliferation<sup>1</sup>. Acute poststreptococcal glomerulonephritis is manifested by a discrete, more densely packed and confluent heavy disposition of immunoglobulin G and complement C3, corresponding to numerous humps noted on the subepithelial side of the capillary walls.<sup>2</sup> Patients with garland-pattern more frequently develop nephrotic syndrome compared to those with the other types. There were also cases with a complete disappearance of proteinuria, especially in younger patients, but other patients still had a distinct proteinuria after months to years indicating a protracted or chronic course.<sup>3</sup>

## **ACKNOWLEDGMENTS**

We are very grateful to Osmar M Silva and Edienny V Lobato.

## Rafael SA Lima, Marcio Dantas, Gyl EB Silva<sup>2\*</sup>

<sup>1</sup>Division of Nephrology, Faculty of Medicine of Ribeirão Preto, University of São Paulo, São Paulo, Brazil <sup>2</sup>Department of Pathology, Faculty of Medicine of Ribeirão Preto, University of São Paulo, São Paulo, Brazil \*E-mail: gyleanes@ig.com.br

## **REFERENCES**

- 1. Meyer-Schwesinger C, Dehde S, Klug P, et al. Nephrotic syndrome and subepithelial deposits in a mouse model of immune-mediated anti-podocyte glomerulonephritis. J Immunol. 2011;187:3218-29.
- Sorger K. Postinfectious glomerulonephritis: subtypes, clinicopathological correlations, and follow-up studies. Veroff Pathol. 1986;125:1-105.
- 3. Sorger K, Gessler M, Hübner FK, et al. Follow-up studies of three subtypes of acute postinfectious glomerulonephritis ascertained by renal biopsy. Clin Nephrol. 1987;27:111.